



iJRASET

International Journal For Research in
Applied Science and Engineering Technology



INTERNATIONAL JOURNAL FOR RESEARCH

IN APPLIED SCIENCE & ENGINEERING TECHNOLOGY

Volume: 9 Issue: III Month of publication: March 2021

DOI: <https://doi.org/10.22214/ijraset.2021.33514>

www.ijraset.com

Call:  08813907089

E-mail ID: ijraset@gmail.com

Convolutional Neural Networks for Diabetic Retinopathy Macular Edema from Color Fundus Image

K. Kiruthikadevi¹, K. Birundha², T. Dhanasri³, V. Geetha⁴, V. Priya⁵

¹Assistant Professor, ^{2,3,4,5}UG Student– Final Year, Department of Computer Science and Engineering, Nandha College of Technology, Perundurai, Tamilnadu, India

Abstract: Diabetic macular edema (DME) is a high level side effect of diabetic retinopathy and can prompt irreversible vision misfortune. A two-stage strategy for the location and grouping of DME seriousness from shading fundus pictures is proposed. DME recognition is completed through an administered learning approach utilizing the ordinary fundus pictures. A component extraction Strategy is acquainted with catch the worldwide qualities of the fundus pictures and segregate the ordinary from DME pictures. Sickness seriousness is surveyed utilizing a rotational lopsidedness metric by inspecting the evenness of macular district. In proposed measure, we will utilize shading fundus picture to identify the seriousness of Diabetes Macular Edema. Through this shading fundus picture the particular of infection is simple because of this shading change. The presentation of the proposed strategy and highlights are considered in contrast to a few freely accessible datasets. The recognition execution has an affectability of 100% with particularity somewhere in the range of 74% and 90%. Cases requiring prompt reference are distinguished with an affectability of 100% and explicitness of 97%. Disease severity is assessed using a rotational asymmetry metric by examining the symmetry of macular region. In proposed process, we will use color fundus image to detect the severity of Diabetes Macular Edema. Through this color fundus image the specification of disease is easy due to this color change. The performance of the proposed methodology and features are evaluated against several publicly available datasets. The detection performance has a sensitivity of 100% with specificity between 74% and 90%. Cases needing immediate referral are detected with a sensitivity of 100% and specificity of 97%. The severity classification accuracy is 81% for the moderate case and 100% for severe cases. These results establish the effectiveness of the proposed solution. These out comes build up the adequacy of the proposed arrangement. The seriousness arrangement precision is 81% for the moderate case and 100% for extreme cases. These outcomes build up the adequacy of the proposed arrangement.

I. INTRODUCTION

DME is for the most part distinguished straightforwardly or by implication. Direct ways are utilizing stereoscopy for manual assessment) or optical processed tomography pictures. Backhanded technique is by recognizing the presence of hard exudates (HE) in the retina. HE are framed because of emission of plasma from vessels coming about because of the inconveniences of retinal vasculature and could prompt retinal expanding. In shading fundus pictures they show up as yellow–white stores.

Distinguishing the presence of hard exudates (HE) in various territories of retina is presently viewed as a standard strategy to survey DME from shading fundus pictures The seriousness of the danger of edema is assessed dependent on the nearness of HE to the macula, which is characterized to be a roundabout area focused at fovea and with one optic plate (OD) breadth. The danger for DME increments when the HE areas approach the macula, with the danger being the most noteworthy when they are inside the macula. This is a significant factor in DME evaluation for additional reference of the patients to a specialist. Diabetes can likewise cause other retinal confusions which are all in all named as diabetic retinopathy (DR). Given the potential for vision misfortune and visual deficiency because of DR, screening programs have been dispatched in numerous nations and shading fundus picture frames the reason for manual evaluation in screening. Such manual evaluation anyway isn't adaptable in enormous scope screening situation, especially in agricultural nations either because of the shortage of talented labor or inaccessibility of top of the line imaging gear at the mark of care.

II. RELATED WORKS

L. Giancardo et al [1] Diabetic macular edema (DME) is a typical vision undermining intricacy of diabetic retinopathy which can be surveyed by identifying exudates (a kind of splendid injury) in fundus pictures. In this work, two new techniques for the recognition of exudates are introduced which don't utilize a managed learning step; accordingly, they don't need marked injury preparing sets which are tedious to make, hard to get and inclined to human mistake. We present another dataset of fundus pictures from different ethnic gatherings and levels of DME which we have made freely accessible.

We assess our calculation with this dataset and contrast our outcomes and two late exudates division calculations. Fabrice Meriaudeau et al [2] Retinal fundus pictures gained with nonmydriatic computerized fundus cameras are flexible instruments for the determination of different retinal infections. Due to the convenience of more current camera models and their generally ease, these cameras can be utilized by administrators with restricted preparing for telemedicine or point-of-care (PoC) applications. We propose a novel strategy that utilizes uncalibrated different view fundus pictures to dissect the expanding of the macula. This advancement empowers the recognition and quantitative estimation of swollen territories by far off ophthalmologists. This ability isn't accessible with a solitary picture and inclined to blunder with sound system fundus cameras. We additionally present programmed calculations to gauge highlights from the reproduced picture, which are valuable in PoC computerized determination of early macular edema, e.g., before the presence of exudation. The method introduced is isolated into three sections: initial, a preprocessing strategy all the while improves the dim microstructures of the macula and levels the picture; second, all accessible perspectives are enrolled utilizing no morphological scanty highlights; at long last, a thick pyramidal optical stream is determined for every one of the pictures and measurably joined to fabricate a credulous tallness guide of the macula. Michael Richard Hee et al [3] to assess optical soundness tomography, another method for high-goal cross-sectional imaging of the retina, for quantitative evaluation of retinal thickness in patients with macular edema. Configuration: Survey assessment with optical lucidness tomography of patients with macular edema. Setting: Referral eye focus. Patients: Forty-nine patients with the clinical conclusion of diabetes or diabetic retinopathy and 25 patients with macular edema optional to retinal vein impediment, uveitis, epiretinal film arrangement, or waterfall extraction. Primary Outcome Measures: Correlation of optical lucidness tomograms with cut light biomicroscopy, fluorescein angiography, and visual sharpness. Results: Optical rationality tomograms of cystoid macular edema firmly related to known histopathologic attributes. Quantitative estimation of retinal thickness is conceivable due to the very much characterized limits in optical reflectivity at the inward and external edges of the neurosensory retina. Sequential optical lucidness tomographic assessments permitted following of both the longitudinal movement of macular thickening and the goal of macular edema after laser photocoagulation. Thomas A Ciulla et al[4] The goal is to survey the most widely recognized reasons for vision misfortune in patients with diabetes with the objective of better overseeing patients with diabetic eye sickness. In this survey, the reasons for vision misfortune, and the clinical assessment and the board of diabetic retinopathy (DR) and diabetic macular edema (DME) are laid out. Patients with diabetes mellitus have an expanded danger of vision misfortune and visual impairment. In patients with diabetes, the essential component answerable for vision misfortune is halfway elaborate DME or clinically critical macular edema (CSME), characterized as vascular spillage bringing about liquid amassing that influences the focal point of the macula. DR and DME are thought to result from the impacts of unreasonable blood glucose on the vessels that produces micro vascular harm. The movement of DR can be eased back by serious glycemic and pulse control. Ronald E Klein et al[5] To create agreement in regards to clinical infection seriousness arrangement frameworks for diabetic retinopathy and diabetic macular edema that can be utilized around the globe, and to improve correspondence and coordination of care among doctors who care for patients with diabetes. Report with respect to the improvement of clinical diabetic retinopathy illness seriousness scales. A gathering of 31 people from 16 nations, addressing extensive ophthalmology, retina subspecialties, endocrinology, and the study of disease transmission. An underlying clinical characterization framework, in light of the Early Treatment Diabetic Retinopathy Study and the Wisconsin Epidemiologic Study of Diabetic Retinopathy distributions, was flowed to the gathering ahead of a workshop. Nathan Silberman et al [6] Diabetic retinopathy, an eye problem brought about by diabetes, is the essential driver of visual deficiency in America and more than 99% of cases in India. India and China presently represent more than 90 million diabetic patients and are nearly a blast of diabetic populaces. This may bring about an uncommon number of people turning out to be visually impaired except if diabetic retinopathy can be distinguished early. Aravind Eye Hospitals is the biggest eye care office on the planet, dealing with more than 2 million patients each year. The emergency clinic is on a gigantic drive all through southern India to distinguish diabetic retinopathy at a beginning phase. Keeping that in mind, a gathering of 10 – 15 doctors are liable for physically diagnosing more than 2 million retinal pictures each year to recognize diabetic retinopathy. While the undertaking is incredibly difficult, an enormous part of cases end up being ordinary demonstrating that quite a bit of this time is spent diagnosing totally typical cases.

III. SYSTEM DESIGN

Filling in the macular area of retina which is usually called macular edema, is a bother of the eye much of the time inciting lessened constraint of vision. Diabetic macular edema (DME) caused as a result of diabetes is a high peril bother which can cause irreversible loss of vision. Early ID of even a minor sign of DME is principal as it would moreover appear with no external indications. At the point when distinguished during retinal appraisal, it demands speedy therapy going from glycemic and beat control, to laser operation.

To develop a response for modified DME assessment, beginning a decision module is expected to support the presence or nonattendance of HE in a given normal fundus picture. At the point when their quality is asserted, a resulting module needs to study the macular region for assessing the threat of showing DME. In like manner, in this work, we propose a two-stage system for revelation and assessment of DME. The accompanying region gives a blueprint of the past turn out finished for recognizing the presence of HE followed by a design of the proposed procedure. Such manual evaluation anyway isn't adaptable in huge scope screening situation, especially in agricultural nations either because of the shortage of talented labor or inaccessibility of very good quality imaging gear at the mark of care. Arrangements, for example, tele screening utilizing perpetual and portable units to empower screening of retinal issues in distant territories have been proposed. A few endeavors have been accounted for towards building a mechanized answer for DR recognition. Inspired by these endeavors, we intend to build up an answer for programmed evaluation of DME from shading fundus pictures. In order to develop a solution for automatic DME assessment, first a decision module is required to validate the presence or absence of HE in a given color fundus image. Once their presence is confirmed, a second module has to assess the macular region for measuring the risk of exhibiting DME.

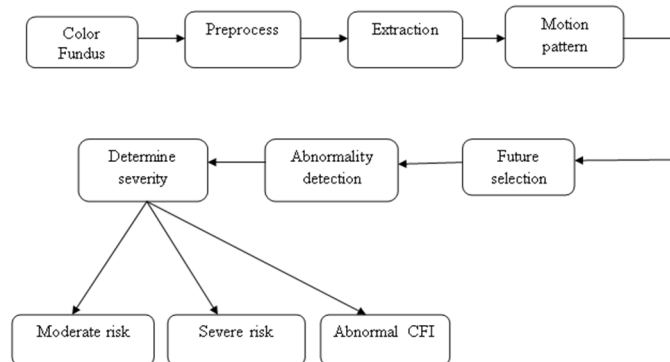

Figure 1 Architecture diagram of convolutional neural networks for Diabetic Retinopathy Macular Edema from color Fundus Images

A. Color Fundus Image (CFI)

In this module, we are giving shading fundus picture as info, which will prompt recognize the seriousness of diabetes vision level.

B. Preprocessing of CFI

Preprocessing is the strategy for incorporate smoothing, examining, and sifting. In this method we will do decrease the commotions by utilizing channels. Separating is utilized to eliminate the undesirable commotions in a picture.

C. Region of Interest Extraction

In this module, the information picture is given to typical subspaces measure after done the preprocessing of CFI. Since the severity of DME is resolved dependent on the location of HE groups comparative with the macula, the pictures procured for DME identification usually center on the macular locale.

D. Generation of Motion Patterns

The formation of a movement design is inspired by the impact of movement on organic PC visual framework. These frameworks address a scene as a bunch of spatially tested by a picture. This testing is uniform in cameras while it is log polar in human eyes.

E. Feature Selection

The feature vectors for a normal retina will have relatively uniform values resulting in a compact normal subspace. These feature vectors are used for learning the subspace corresponding to normal images.

F. Abnormality Detection

In this methodology, a grouping limit is shaped in the element space around the subspace comparing to ordinary cases. In the event that another picture, when changed to this component space, exists in this limit, at that point it is delegated typical and strange something else.

G. Advantages

- 1) Detecting the presence of hard exudates in various territories of retina is currently viewed as a standard strategy to evaluate DME from shading fundus pictures.
- 2) The decrease on schedule and exertion will be critical where a dominant part of patients evaluated for sicknesses end up being typical.
- 3) Combined successively and shrewdly, these strategies give a compelling framework to the ID of different injuries paying little heed to their surface, structure, scale, and so on.

IV. RESULT

We have proposed and assessed a technique for DME discovery and evaluation. The critical commitments of this work are: 1) a progressive way to deal with the issue, 2) a novel portrayal for the principal level, to characterize a picture as typical/strange, and 3) a rotational lopsidedness measure for the subsequent level, to survey the seriousness of danger of DME. The epic portrayal catches the worldwide picture attributes. Such worldwide highlights have not been utilized effectively before for HE location. In the principal level, a regulated procedure dependent on learning the picture attributes of just ordinary patients is utilized for identifying the unusual cases relating to HE.

V. CONCLUSION AND FUTURE ENHANCEMENT

This methodology has the characteristic benefit of diminishing the exertion of building a CAD framework by eliminating the requirement for explained unusual pictures. Such comments are needed for both administered and solo arrangement plans to discover appropriate framework boundaries for discovery. The methodology encourages isolating the typical patients from those showing sickness indications, as drilled in DR screening. There is no requirement for either preprocessing the first pictures or post preparing the outcomes, to deal with the bogus alerts because of fluctuation saw across shading fundus pictures. This is because of the proposed worldwide highlights. The proposed strategy is demonstrated to be powerful in recognizing DME for testing cases. For the fundus picture, we can see that HE show as weak sores while in faint HE can be seen over an intricate foundation.

REFERENCES

- [1] L. Giancardo, F. Meriaudeau, T. P. Karnowski, Y. Li, K. W. Tobin, Jr., and E. Chaum, "Automatic retina exudates segmentation without a manually labeled training set," in Proc. 2011 IEEE Int. Symp. Biomed. Imag: From Nano to Macro, Mar. 2011, pp. 1396–1400.
- [2] L. Giancardo, F. Meriaudeau, T. Karnowski, K. Tobin, E. Grisan, P. Favaro, A. Ruggeri, and E. Chaum, "Texture less macula swelling detection with multiple retinal fundus images," IEEE Trans. Biomed. Eng., vol. 58, no. 3, pp. 795–799, Mar. 2011.
- [3] M. R. Hee, C. A. Puliafito, C. Wong, J. S. Duker, E. Reichel, B. Rutledge, J. S. Schuman, E. A. Swanson, and J. G. Fujimoto, "Quantitative assessment of macular edema with optical coherence tomography," Arch. Ophthalmol., vol. 113, no. 8, pp. 1019–1029, Aug. 1995.
- [4] J. Davidson, T. Ciulla, J. McGill, K. Kles, and P. Anderson, "How the diabetic eye loses vision," Endocrine, vol. 32, pp. 107–116, Nov. 2007.
- [5] C. P. Wilkinson, F. L. Ferris, R. E. Klein, P. P. Lee, C. D. Agardh, M. Davis, D. Dills, A. Kampik, R. Pararajasegaram, and J. T. Verdager, "Proposed international clinical diabetic retinopathy and diabetic macular edema disease severity scales," Am. Acad. Ophthalmol., vol. 110, no. 9, pp. 1677–1682, Sep. 2003.
- [6] R. F. N. Silberman, K. Ahlrich, and L. Subramanian, "Case for automated detection of diabetic retinopathy," Proc. AAAI Artif. Intell. Development (AI-D'10), pp. 85–90, Mar. 2010.
- [7] M. Verma, R. Raman, and R. E. Mohan, "Application of tele ophthalmology in remote diagnosis and management of adnexal and orbital diseases," Indian J. Ophthalmol., vol. 57, no. 5, pp. 381–384, Jul. 2009.
- [8] M. D. Abramoff, M. Niemeijer, M. S. Suttorp-Schulten, M. A. Viergever, S. R. Russell, and B. van Ginneken, "Evaluation of a system for automatic detection of diabetic retinopathy from color fundus photographs in a large population of patients with diabetes," J. Diabetes Care, vol. 31, no. 2, pp. 193–198, Nov. 2007.
- [9] S. Philip, A. Fleming, K. Goatman, S. Fonseca, P. McNamee, G. Scotland, G. Prescott, P. F. Sharp, and J. Olson, "The efficacy of automated disease/no disease grading for diabetic retinopathy in a systematic screening programme," Br. J. Ophthalmol., vol. 91, no. 11, pp. 1512–7, Nov. 2007.
- [10] H. Jaafar, A. Nandi, and W. Al-Nuaimy, "Detection of exudates in retinal images using a pure splitting technique," in Proc. Annu. Int. Conf. IEEE Eng. Med. Biol. Soc. (EMBC), Aug. 2010, pp. 6745–6748.
- [11] Nandagopal S, Arunachalam VP, KarthikS, "A Novel Approach for Mining Inter-Transaction Itemsets", European Scientific Journal, Vol.8, pp.14-22, 2012.
- [12] V.S. Suresh kumar "Frequent Pattern Complex query management using FIUT Approach", South Asian Journal of Engineering and Technology, pp: 300-304, issue 204, volume 202, 2018
- [13] Sureshkumar V S, Chandrasekar A, "Fuzzy-GA Optimized Multi-Cloud Multi-Task Scheduler For Cloud Storage And Service Applications" International Journal of Scientific & Engineering Research, Vol.04, Issue.3,pp-1-7, 2013
- [14] E.Prabhakar,V.S.Sureshkumar, Dr.S.Nandagopal, C.R.Dhivyaa, Mining Better Advertisement Tool for Government Schemes Using Machine learning " , International Journal of Psychosocial Rehabilitation, Vol.23,Issue.4, pp. 1122-1135, 2019.
- [15] Prabhakar E, " Enhanced adaboost algorithm with modified weighting scheme for imbalanced problems, The SIJ transaction on Computer science & its application,Vol.6,Issue.4, pp.22-26, 2018.
- [16] Suresh kumar V S ,Thiruvankatasamy S, Sudhakar R, "Optimized Multicloud Multitask Scheduler For Cloud Storage And Service By Genetic Algorithm And Rank Selection Method", Vol.3,Issue.2, pp.1-6, 2014



- [17] Nandagopal S, Malathi T, "Enhanced Slicing Technique for Improving Accuracy in Crowd Sourcing Database", International Journal of Innovative Research in Science, Engineering and Technology, Vol.3, Issue.1, pp.278-284, 2014
- [18] Prabhakar E, Santhosh M, Hari Krishnan A, Kumar T, Sudhakar R, "Sentiment Analysis of US Airline Twitter Data using New Adaboost Approach", International Journal of Engineering Research & Technology (IJERT), Vol.7, Issue.1, pp.1-6, 2019
- [19] V.S. Suresh kumar "E-Farming by means of E-Mandi Process", International Journal of Research and Advanced Development (IJRAD), ISSN: 2581-4451, pp: 55-57, Issue 6, volume 2, 2019
- [20] S Nandagopal, S Karthik, VP Arunachalam, "Mining of meteorological data using modified apriori algorithm", European Journal of Scientific Research, Vol. 47, no.2, pp. 295-308, 2010.
- [21] E Prabhakar, R Parkavi, N Sandhiya, M Ambika, "Public Opinion Mining for Government Scheme Advertisement", International Journal of Information Research and Review, Vol. 3, no.4, pp2112-2114, February 2016.
- [22] E Prabhakar, G Pavithra, R Sangeetha, G Revathy, "Mining Better Advertisement Tool For Government Schemes", International Journal For Technological Research In Engineering, Vol. 3, no.5, pp1023-1026, January 2016.
- [23] Karthik.S. Nandagopal.S, Arunachalam.V.P., "Mining of Datasets with Enhanced Apriori Algorithm", Journal of Computer Science, Vol. 8, no.4, pp599-605, 2012.
- [24] Nandagopal.S. Malathi.T., "Enhanced Slicing Technique for Improving Accuracy in Crowd Sourcing Database", International Journal of Innovative Research in Science, Engineering and Technology, Vol. 3, no.1, pp278-284, 2014.
- [25] V Dharani S Thiruvenkatasamy, P Akhila, V Arjitha, K Bhavadharani, "A MD5 Algorithm Approach to Monitor Village Using Mobile Application", South Asian Journal of Engineering and Technology, Vol. 8, no.s1, 2019.



10.22214/IJRASET



45.98



IMPACT FACTOR:
7.129



IMPACT FACTOR:
7.429



INTERNATIONAL JOURNAL FOR RESEARCH

IN APPLIED SCIENCE & ENGINEERING TECHNOLOGY

Call : 08813907089  (24*7 Support on Whatsapp)